SUPPLEMENTARY FIGURES

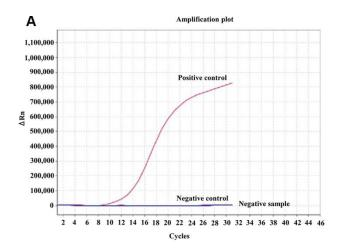

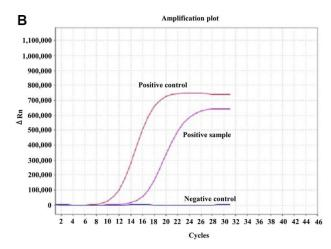

Supplementary Figure 1. Identification of BRAF mutations. (A) Sample curve with the wild-type BRAF gene. (B) Sample curve with the mutant BRAF gene.

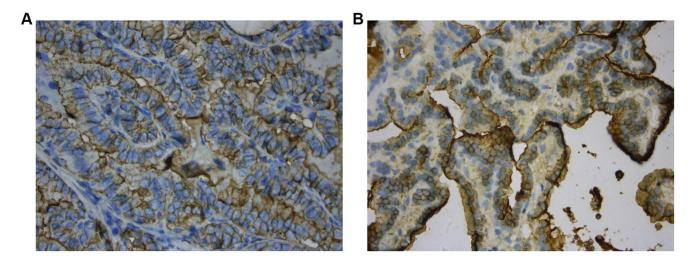

Supplementary Figure 2. In some patients, we also found some ambiguous staining of HBME1, which were concentrated in the benign nodules and non-staining in the malignant nodules (A) Diffusely positive HBME-1 cytoplasmic with membranous staining and luminal accentuation is shown in a patient with papillary thyroid carcinoma (X100). (B) Diffusely positive HBME-1 cytoplasmic with membranous staining and luminal accentuation is shown in thyroid nodule tissues (X100).